Epithelial Membrane Antigen (EMA)

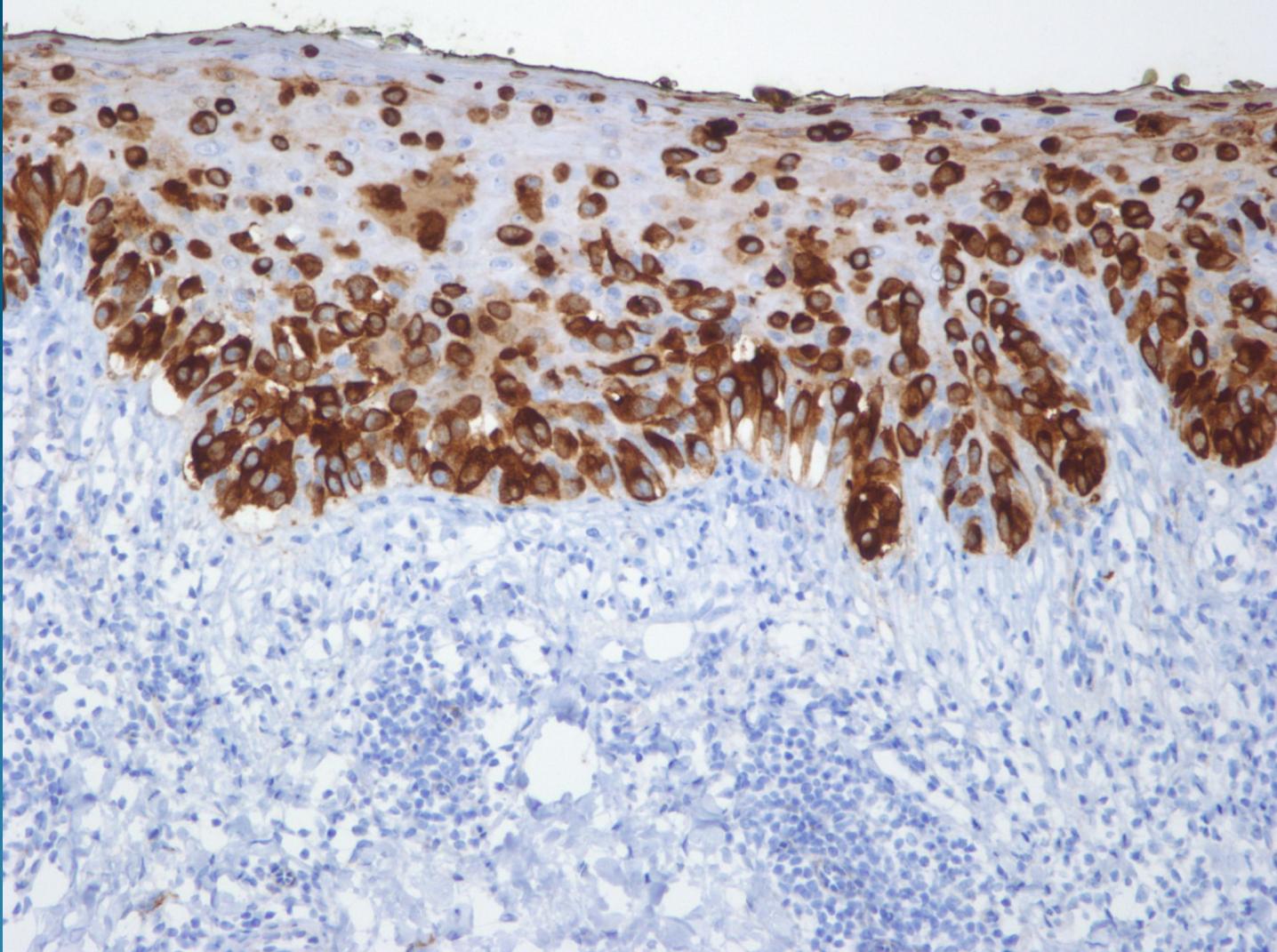

What is the best diagnosis?

- A. Paget's disease
- B. Amelanotic Malignant Melanoma in Situ
- C. Bowen's disease
- D. Hidroacanthoma Simplex
- E. Metastatic Epidermotropic Merkel Cell Carcinoma

Paget's Disease of the Nipple

Atypical intraepithelial cells arranged in clusters and Individual cells



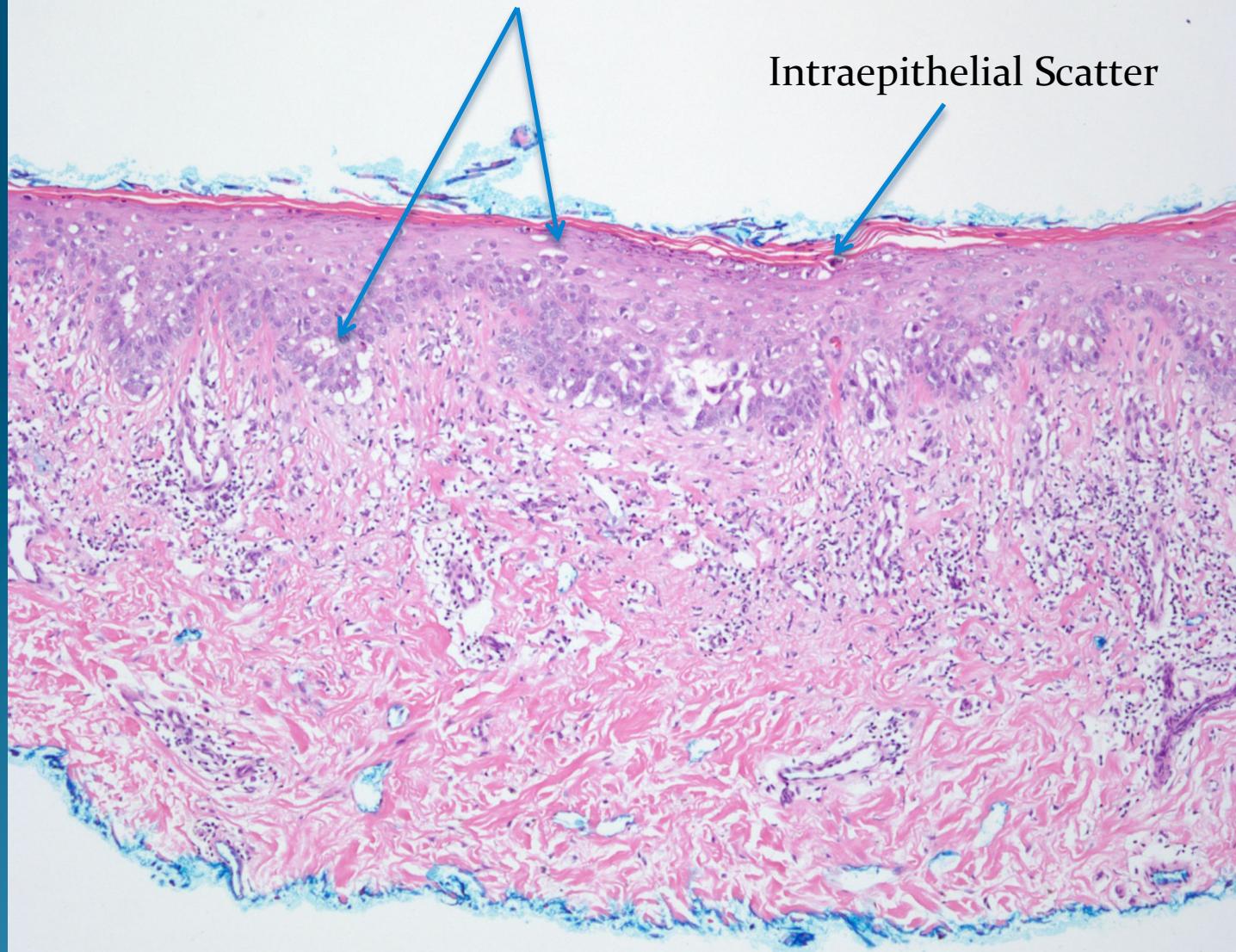

Confirm with Immunostains